

Pneumatized articular tubercle and discontinuity of the temporal bone mandibular fossa: a computed tomographic study

Neumatización del tubérculo articular y discontinuidad de la fosa mandibular del temporal: estudio mediante tomografía computarizada

ROSA FERRER¹, ADALSA HERNÁNDEZ-ANDARA², ANA ISABEL ORTEGA-PERTUZ³

- ¹ Specialist in Maxillary Orthopedics. Graduate Studies Division, School of Dentistry, Universidad del Zulia, Maracaibo, Zulia State, Venezuela
- ² PhD in Oral Diagnostics, Sub-Area of Radiology. Dental-maxillofacial Imaging Unit, Félix Boada Clinic, Caracas, Venezuela
- ³ PhD in Dentistry. Area of Forensic Dentistry, Research Institute, School of Dentistry, Universidad del Zulia, Maracaibo, Zulia State, Venezuela

Abstract

Introduction: air cells in the articular tubercle and the discontinuity of the cortical mandibular fossa are sites of minimal resistance, favoring the extension of various pathologies, which should be differentiated from similar processes involving bone expansion/destruction. The aim of this study was to assess pneumatized articular tubercle (PAT) and discontinuity of the temporal bone's mandibular fossa (DMF) through computed tomography (CT), focusing on its distribution by age, sex, and laterality. **Methods:** 200 CT studies including both temporomandibular joints (TMJ) were selected, recording age, sex, presence/absence of PAT and DMF and their laterality. **Results:** 19% of patients had some anatomical variants. PAT was seen in 15.5% of cases (n = 31), 21 females (67.74%) and 10 males (32.26%). DMF was seen in seven cases (3.5%), all in females. 51.62% of PAT were bilateral, and 85.71% of DMF were unilateral. **Conclusions:** the sample under study has a high prevalence of PAT. DMF should be considered in the evaluation of TMJ by CT, with this being the method of choice to assess bone structures and air spaces in temporal bone.

Keywords: temporomandibular joint, temporal bone, computed tomography

Resumen

Introducción: las celdillas aéreas en el tubérculo articular y la discontinuidad de la cortical de la fosa mandibular representan sitios de mínima resistencia que pueden facilitar la extensión de diversas patologías y es importante diferenciarlas de procesos con aspecto semejante que cursan con expansión/destrucción ósea. El objetivo del presente estudio consistió en estudiar la neumatización del tubérculo articular (NTA) y la discontinuidad de la fosa mandibular (DFM) del hueso temporal, observadas a través de tomografía computarizada (TC), con énfasis en su distribución por edad, sexo y lateralidad. **Métodos:** se seleccionaron 200 estudios de TC que incluyeran ambas articulaciones temporomandibulares (ATM). Se registró la edad, sexo, presencia/ausencia de NTA y DFM y su lateralidad. **Resultados:** el 19% de los pacientes presentó algunas de las variantes anatómicas. La NTA fue observada en el 15,5% de los casos (n=31), 21 (67,74%) de sexo femenino y 10 (32,26%) de sexo masculino. La DFM se evidenció en siete (3,5%) casos, todos del sexo femenino. El 51,62% de la NTA fue de tipo bilateral, y el 85,71% de la DFM se encontró unilateralmente. **Conclusiones:** existe una alta frecuencia de NTA en la muestra estudiada, la DFM es un hallazgo a considerar en la evaluación de la ATM mediante TC, siendo que este método es de elección para valorar estructuras óseas y espacios aéreos en el hueso temporal.

Palabras clave: articulación temporomandibular, hueso temporal, tomografía computarizada

Submitted: March 1/2019 - Accepted: May 28/2019



How to quote this article: Ferrer R, Hernández-Andara A, Ortega-Pertuz AI. Pneumatized articular tubercle and discontinuity of the temporal bone mandibular fossa: a computed tomographic study. Rev Fac Odontol Univ Antioq. 2019; 31(1-2): 36-46. DOI: <http://dx.doi.org/10.17533/udea.rfo.v31n1-2a3>

INTRODUCTION

Pneumatization refers to the development of air-filled cavities or air cells in bones, which may exist in various locations of the skull, including the temporal bone.¹⁻⁶ Five regions have been described in it: middle ear, mastoid apophysis, peri-labyrinth, petrous apex, and accessory.^{1,7,8}

The pneumatization of the temporal bone performs important functions, such as protecting the inner ear from external air pressure changes, reducing the skull's weight by acting as a buffer against external injuries, and enabling the exchange of gases from the blood mucus barrier in mastoid cavities, which provides stable pressure in the middle ear, a key function in the transmission of sound.^{9,10}

The term pneumatized articular tubercle (PAT) of temporal bone, first introduced by Tindall and Matteson,¹¹ refers to the accessory cells at the root of the zygomatic arch and the articular tubercle (AT), with the following radiological characteristics: 1) they form an asymptomatic radiolucent defect in the temporal zygomatic apophysis with a mastoid cell-like appearance, 2) they spread up to the AT without going beyond the zygomatic-temporal suture, 3) absence of increased volume or signs of zygoma destruction.

The cause of PAT is still unknown but may be similar to that of other pneumatized areas, such as mastoid apophysis, with the most popular theory for it being the resorption of the diploe by active invasion of the tympanic epithelium. Pneumatization of the mastoid apophysis is almost complete by the age of five, but air cells can develop into adulthood. The zygomatic apophysis cells are formed after age nine, but there is

no certainty as to at what time they begin to form in the AT.^{1,8,12}

PAT can be observed in orthopantomography, which was considered the initial method for examining AT due to its low cost and low radiation dose compared with tomographic imaging.^{1,2,4,11,13-24} However, the latter is not likely to overlap with anatomical structures as in conventional imaging, and they exceed the diagnostic accuracy in the evaluation of air spaces in the temporal bone.^{3,6,5,10,25,26}

The roof of the temporal mandibular fossa (MF) is a thin sheet of bone separating the temporomandibular joint (TMJ) from the middle cranial fossa, with thickness ranging from 0.2 to 4.0 mm.^{27,28} This thickness difference may be due to the spatial resolution of the imaging method, the ratio of the image plane to the object being observed, the measuring tool used, the origin of the sample, and even by the conditions of the TMJ under study.²⁸⁻³⁰ In our practice, we have seen interrupted cortical fossa roof in multi-slice computed tomography (MSCT) images, suggesting the presence of fine channels or small cavities in the MF, as stated by Carter et al¹⁴ and Eckerdal et al.³¹ This possible anatomical variation will be called "discontinuity of the mandibular fossa" (DMF) in this study.

Identifying these anatomical variants is important because they form areas of minimal resistance in the temporal bone, possibly enabling the extension of tumors, inflammation, infection or fracture of the TMJ,^{1,6,12,16,32-35} and complicating surgical procedures in the joint.^{5,6,13} In consequence, the present study is aimed at evaluating PAT and DMF through CT, with a focus on their distribution by age, sex, and laterality.

METHODS

Sampling

This was a descriptive, retrospective, field study using a convenience sample of CT images from 200 patients: 151 females (75.5%) and 49 males (24.5%) requiring examination of maxillo-mandibular structures in the period January 2012-May 2013. As inclusion criteria, images showing both temporomandibular joints were used, excluding cases with facial abnormalities, pathologies, surgical procedures, or trauma in surrounding areas.

The patients were aware of their images being used for teaching and research purposes, so they signed an informed consent for this study, guaranteeing anonymity. Being a retrospective study, it was not deemed necessary to consult the institution's Ethics Committee.

Procedures and techniques

Obtaining the tomographic images

All images were obtained in a 16-channel multi-slice CT scanner (Brightspeed, GE Healthcare, WI, USA), with patients in supine position and support for the skull, which was perpendicularly located by Camper's plane towards the scanner's table. Prior preparation of patient was not necessary. The images were obtained using the following parameters: slice width: 0.625 mm,

pitch: 0.3 mm, 120 Kv, 100 mA, FOV for head, with bone tissue filter.

Analyzing tomographic images

Digital Imaging and Communications in Medicine (DICOM) images were analyzed by a single examiner—a maxillofacial radiologist with more than 15 years of experience in the field—using an Advantage Workstation (AW Volume Share 5, GE Healthcare, WI, USA) to obtain volumetric images in Multiplanar Reconstruction (MPR) and 3D, in order to assess the joints' axial, sagittal and coronal planes. The observer was previously calibrated using 10% of the sample in order to define the criteria for the identification of PAT and DMF.

Data on each patient's age, sex, presence or absence of PAT and presence or absence of DMF were recorded, as well as the laterality of the findings (unilateral or bilateral). PAT was verified in the presence of one or more hypodense images similar to mastoid cells, with no evidence of increased size in the anatomical structure nor destruction of the cortical (Figure 1), according to the criteria set forth by Tyndall and Mateson.¹¹ DMF was verified in cases in which there was a hypodense zone at the center of the cortical, belonging to the fossa roof (Figure 2), confirmed with observations in the sagittal and coronal planes. As information was recorded for both TMJs, 400 joints were available.

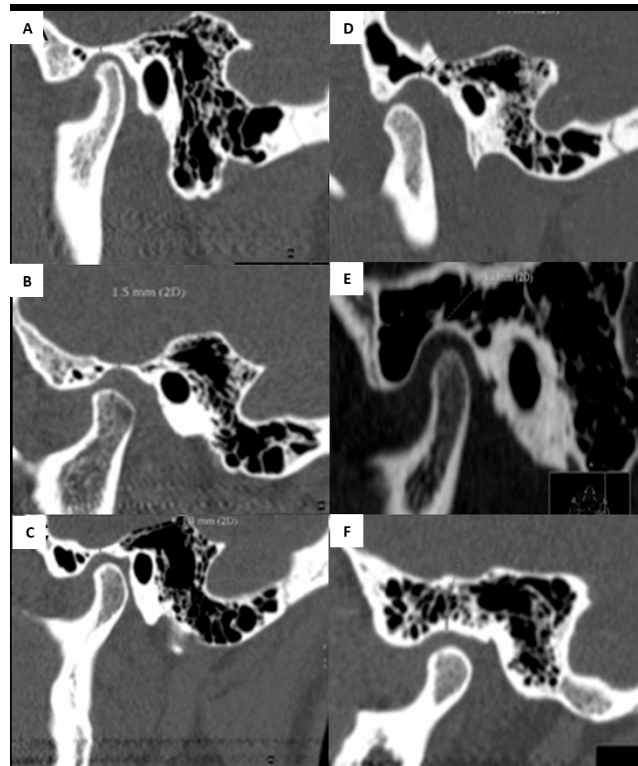

Figure 1. Extension of the pneumatized articular tubercle of the temporal bone as seen in CT images. In A, B and C, pneumatization is limited to the tubercle. In D, E and F pneumatization goes on to the bottom of the mandibular fossa. Source: by the authors

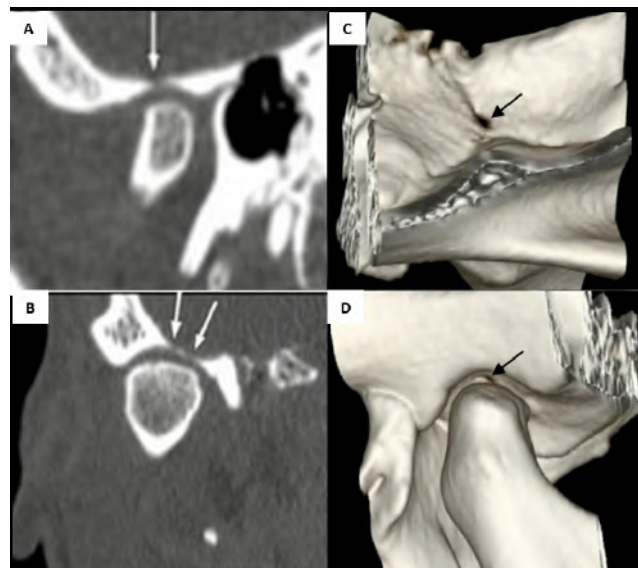

Figure 2. A. Sagittal view and B. Coronal view in CT images, showing (white arrows) the presence of discontinuity of the bottom of the mandibular fossa. Volumetric reconstruction in 3D, C. Endocranial view, D. Endocranial view, showing discontinuity (black arrows). Source: by the authors

In addition, a literature review was conducted in PubMed and Google Scholar, in the search for possible series reporting the prevalence of PAT or DMF in the period 1980-2018, using the following key words: “articular eminence”, “pneumatization”, “articular tubercle pneumatization”, “zygomatic air cell defect”, and “zygomatic process”.

Statistical analysis

The variables were analyzed using descriptive statistics (median, absolute and relative frequencies) in a Windows Excel spreadsheet.

RESULTS

The distribution of the sample per age is shown in Table 1, with the highest percentage of patients in the group of 20-29 years (n = 45, 22.5%). The average age was 41.6 ± 23.4 years. 19% of individuals had any of the studied variants, with 28 cases in females and 10 in males (Table 2). The frequency of PAT was 15.5%, with 21 cases (67.7%) in females and 10 (32.3%) in males. Concerning DMF, only seven patients showed the anatomical variant, with all being females (Figure 3).

Table 1. Sample distribution by chronological age

Age group	aF	rF
0-9	2	1.0
10-19	24	12.0
20-29	45	22.5
30-39	34	17.0
40-49	30	15.0
50-59	37	18.5
60-69	22	11.0
70-79	6	3.0
Total	200	100

aF: absolute frequency, rF: relative frequency (%)

Source: by the authors

Table 2. Frequency of anatomical variants of the temporal component of the temporomandibular joint by sex

Sex	Anatomical variant				Total	
	Presence		Absence		aF	rF
	aF	rF	aF	rF		
Female	28	14.0	123	61.5	151	75.5
Male	10	5.0	39	19.5	49	24.5
Total	38	19.0	162	81.0	200	100.0

aF: absolute frequency, rF: relative frequency (%)

Source: by the authors

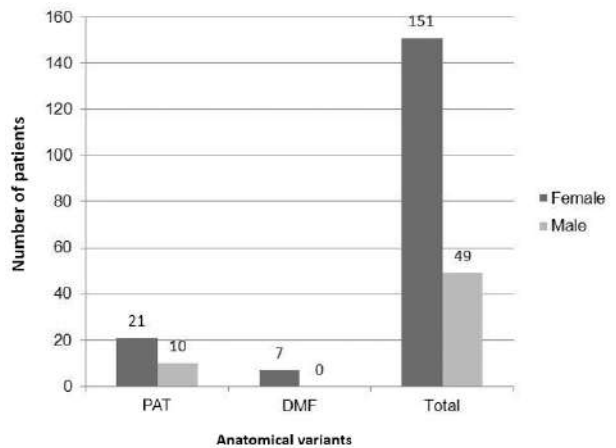

Figure 3. Distribution of pneumatized articular tubercle (PAT) and discontinuity of mandibular fossa (DMF) by sex

Source: by the authors

Table 3 shows the distribution according to the presence or absence of variants per age group. It shows that no patient under the age of 10 had any of the variants. PAT was verified in the age range of 10 to 79 years (average age 42.83 ± 21.27). DMF was verified in the age range of 20 to 79 years (average age 49.5 ± 18.44). Concerning uni- or bilateral localization (Table 4), most cases with PAT were bilateral, while DMF occurred unilaterally.

Table 3. Frequency of anatomical variants of the temporal component of the temporomandibular joint by age group

Age groups	Anatomical variant						Total	
	PAT		DMF		Absence		aF	rF
	aF	rF	aF	rF	aF	rF		
0-9	0	0.0	0	0.0	2	1.0	2	1.0
10-19	6	3.0	0	0.0	18	9.0	24	12.0
20-29	7	3.5	1	0.5	36	18.0	44	22.0
30-39	5	2.5	1	0.5	27	13.5	33	16.5
40-49	4	2.0	1	0.5	26	13.0	31	15.5
50-59	4	2.0	2	1.0	32	16.0	38	19.0
60-69	4	2.0	1	0.5	18	9.0	23	11.5
70-79	1	0.5	1	0.5	3	1.5	5	2.5
Total	31	15.5	7	3.5	162	81.0	200	100

PAT: pneumatized articular tubercle; DMF: discontinuity of the mandibular fossa; aF: absolute frequency; rF: relative frequency (%)

Source: by the authors

Table 4. Frequency of anatomical variants of the temporal component of the temporomandibular joint per laterality

Anatomical variant	Unilateral		Bilateral	
	aF	rF	aF	rF
PAT	15	48.4	16	51.6
DMF	6	85.7	1	14.3

PAT: pneumatized articular tubercle; DMF: discontinuity of the mandibular fossa; aF: absolute frequency; rF: relative frequency (%)

Source: by the authors

DISCUSSION

There are numerous air-filled cavities inside the skull in addition to the sinuses. These air cells or pneumatization may appear in different locations, including the temporal bone,¹ where the cells are usually limited to the mastoid apophysis, peri-labyrinth and petrous apex, with rare cases of extensions to the squamous part.³⁶

It has been noted that the development of air cells is preceded by the formation of bone cavities, a physiological process related to periosteal activity. The primitive bone marrow in these cavities differs in lax mesenchymal

tissue, and the epithelium invaginates into this connective tissue, producing a mucous membrane which becomes atrophied, leaving a thin lining membrane adhered to the periosteum. The recession of this membrane and the sub-epithelial resorption of bone increase the air cells.^{1,16}

The pneumatization process can be divided into three stages: 1) a childhood stage from birth to the age of two years, 2) a transitional stage from two to five years of age and 3) an adult phase. During the childhood stage, the air cells begin to be visible since the age of two years, in the transitional stage the mastoid undergoes a gradual increase with migration of cells to the periphery, becoming more noticeable over time due to the progressive calcification of their walls. Pneumatization stops in the adult phase.¹⁶ The pneumatization process usually begins prenatally during the 22-24 weeks of gestation. By week 28, the petrous apex begins to pneumatize, and the pneumatization pattern of the temporal bone is completed by the age of 10 years in females and 15 years in males.⁸

According to the literature reviewed for this study, PAT shows a prevalence of 1.90% in orthopantomography, varying from 1.03 to 3.60% in the reported series, in an age range of 6 to 90 years, with 32.32 years in average, showing a slight predilection for males and

the bilateral form (Table 5). Concerning CT and CBCT findings, PAT prevalence was 27.68%, the age range was 5 to 85 years, with 38.45 years in average and bilateral cases being more common (Table 6).

Table 5. Incidence of pneumatized articular tubercle (PAT) of the temporal bone observed in orthopantomography, as reported in the literature

Year	Author	Sample	PAT (%)	Age range	Mean age	Sex		Laterality	
						Female(%)	Male(%)	Unilat(%)	Bilat(%)
1985	Tyndall & Matteson ¹¹	1061	28(2.6)	15-74	32.5	15(53.6)	13(46.4)	5(17.9)	23(82.1)
1986	Kougar et al ¹³	784	8(1.8)	32-69	45.9	7(87.5)	1(12.5)	4(50.0)	4(50.0)
1999	Carter et al ¹⁴	2734	40(1.5)	17-83	49.6	20(50.0)	20(50.0)	32(80.0)	8(20.0)
2001	Hoffman et al ¹⁵	1084	20(1.8)	77-87	43.2	11(55.0)	9(45.0)	16(80.0)	4(20.0)
2005	Orhan et al ¹	1006	19(1.8)	11-90	36.6	12(63.1)	7(36.9)	12(63.1)	7(36.9)
2006	Orhan et al ¹⁶	1049	17(1.6)	7-16	11.2	8(47.1)	9(52.9)	10(59.0)	4(41.0)
2009	Yayuz et al ²	8107	83(1.0)	10-75	26.9	41(49.4)	42(50.6)	56(67.5)	27(32.5)
2010	Srikanth HS et al ¹⁷	600	15(2.5)	20-50	30.2	8(53.3)	7(46.6)	9(60.0)	6(40.0)
2012	Park et al ¹⁸	1400	31(2.2)	9-55	27.5	9(29.0)	22(70.9)	24(17.4)	7(22.6)
2012	Gadda et al ¹⁹	400	11(2.7)	18-65	33.9	5(45.4)	6(54.5)	1(9.1)	10(90.9)
2012	Patil et al ²⁰	7755	141(1.8)	19-75	36.9	50(35.4)	91(64.5)	107(75.8)	34(24.1)
2012	Zamaninazer et al ⁴	2600	94(3.6)	6-81	27.40	59(62.8)	35(37.2)	70(74.5)	24(25.5)
2013	Gupta et al ²¹	800	46(5.7)	4-60	31.43	17(36.6)	26(63.4)	16(34.8)	30(65.2)
2014	Srivahsa et al ²²	1688	50(2.9)	7-18	13.86	27(54.0)	23(46.0)	38(76.0)	12(24.0)
2015	Kishore et al ²³	2500	63(2.5)	19-78	37.40	25(39.6)	38(60.3)	44(69.8)	19(30.1)
2016	Nagaraj et al ²⁴	600	16(2.7)	10-59	25.00	6(37.5)	10(62.5)	11(68.7)	5(31.2)
	Total	37991	750(1.9)	6-90	32.32	359(47.8)	388(52.1)	497(66.2)	250(35.7)

Unilat: unilateral; Bilat.: bilateral

Source: by the authors

Table 6. Incidence of pneumatized articular tubercle (PAT) of the temporal bone observed by computed tomography methods, as reported in the literature

Year	Author	Sample	Method	PAT (%)	Age range	Mean Age	Sex		Laterality	
							Female(%)	Male(%)	Unilat (%)	Bilat.(%)
2011	Miloglu et al ³	514	CBCT	41(8.0)	5-62	30.6	25(61.0)	16(39.0)	31(75.6)	10(24.4)
2013	Ladeira et al ⁵	658	CBCT	140(21.3)	11-85	43.0	-	-	76(54.3)	64(45.7)
2014	Bronoosh et al ²⁵	225	CT	43(9.5)	8-67	-	24(55.8)	19(44.1)	24(55.8)	19(44.1)
2015	Ilguy et al ²⁶	111	CBCT	73(65.8)	-	48.8	-	-	31(27.9)	42(72.1)
2017	Shamshad ⁶	100	CT	12(12.0)	18-65	34.9	-	-	8(66.6)	4(33.3)
2018	Khojastepoor et al ¹⁰	327	CBCT	251(76.7)	9-65	30.5	112(44.6)	139(55.4)	76(30.3)	175(69.7)
2018	Presente estudio	200	CT	31(15.5)	10-79	42.8	21(67.7)	10(31.2)	15(48.3)	16(51.6)
	Total	2135		591(27.6)	5-85	38.4	-	-	261(44.1)	330(55.8)

CBCT: cone beam computed tomography; CT: computed tomography; Unilat: unilateral; Bilat.: bilateral

Source: by the authors

In comparing the results obtained in the present study with previous studies using tomographic imaging methods, it was found out that the frequency of PAT was close to that reported by Shamshad et al⁶ (12%), higher than that reported by Miloglu et al³ (8%) and Bronoosh et al²⁵ (9.6%), and lower than the values observed by Ladeira et al⁵, Ilg y et al²⁶ and Khojastepour et al¹⁰ (21.3%, 65.8%, 76.7% respectively). Concerning mean age, it was similar to that found in the studies by Ladeira et al⁵ and Ilg y et al²⁶ (43.0 and 48.9 years respectively). The minimum age observed for the anatomical variant was close to that reported by Ladeira et al⁵ (11 years), Bronoosh et al²⁵ (8 years) and Khojastepour et al¹⁰ (9 years), suggesting that pneumatization begins before puberty. As for the maximum age, it was slightly higher than that verified by Miloglu et al³ (62 years), Bronoosh et al²⁵ (67 years) and Shamshad et al⁶ (65 years) and lower than that observed by Ladeira et al⁵ (85 years). In terms of sex, most reports, including the present study, show a predilection for females. Bilateral cases were most frequently observed in this and in all studies consulted. Concerning the variations found compared to other studies, these may be due to the source of the sample (dental clinics or other health centers), the age composition of the sample, the criteria for assessing PAT, the ethnic origin of selected patients,⁶ as well as the type and brand of the tomographic equipment.

The various reports on PAT prevalence seem to reflect the impact of the imaging method used for observation; thus, the frequency of PAT observed in tomographic studies is undoubtedly higher than that found in orthopantomography (Tables 5 and 6), and while PAT is visible in the latter, the least superficial mean portion of AT can only be

observed in CT or CBCT, which probably influences the number of cases identified through them.

PAT should be differentiated from other types of radiolucency in the zygomatic arch, including aneurysmal bone cyst, hemangioma, giant cell tumor, eosinophilic granuloma, fibrous dysplasia, and metastasis. While PAT can be incidentally detected in X-rays as asymptomatic radiolucent images of non-expansive characteristics, all the other conditions present a painful increase in size and radiographically show a destructive appearance.^{3,5,12}

It has been reported that the correlation between actual bone thickness and that shown by CT is high for structures of one millimeter or more, while those with dimensions below the spatial resolution of the equipment show a progressive difference between such thicknesses. Also, in clinical situations, the inclination of the bone wall varies in relation to the image plane, demonstrating that the combination of a bone wall with less than one millimeter in thickness and an inclination of 35° results in an image bigger than the actual thickness.^{29,30} In such circumstances, over-estimation would risk overlooking the presence of DMF. Moreover, it should be noted that the discontinuity of the cortical is a very thin bone that cannot be observed due to the size of the voxel;²⁸ therefore, future research should seek the characterization of this possible anatomical variant of the temporal bone, as well as the influence of imaging parameters and the type of CT scanner used.

The importance of identifying these anatomical variations is that if bone thickness is reduced by the air cells or there is a discontinuity in the cortical, the extension of pathological processes in the TMJ

would be facilitated due to the lower resistance in the area, so that tumors in the mastoid process and the ear could spread into the joint, while otitis or mastoiditis, as they involve the joint, would result in ankylosis of the joint.^{1,5,28} On the other hand, it has been found that the presence of air in the TMJ may be associated with acute fracture of the temporal bone,^{25,32,33} because surgical procedures performed on a temporal bone with such variations, as well as those performed on the mandibular bone component of TMJ or related soft tissues, could be complicated by unintended penetration of instruments, which may result in dural leakage, brain-spinal fluid leakage, intracranial infection or hemorrhage.^{3,10,12,25} It has also been noted that an extensive PAT could be a contraindication for tuberclectomy or tubercleplasty.^{3,25}

In conclusion, CT helped identify PAT and DMF, studied anatomical variants with areas of minimal resistance that can facilitate the spread of pathologies and lesions of the TMJ to the median cranial fossa, as well as contraindicate a number of surgical acts that

while altering their integrity could establish the aforementioned communication.

ACKNOWLEDGMENTS

We thank the F liz Boada Clinic in Caracas, Venezuela, for the technical support and access to the images used in this study.

CONFLICT OF INTEREST

The authors declare that they have no conflict of interest.

CORRESPONDING AUTHOR

Adalsa Hern ndez-Andara
Unidad de Imagen Dentomaxilofacial,
Cl nica F liz Boada
adalsah@gmail.com
Calle Bol var, Baruta
(+58412) 316 00 90
Caracas, Venezuela

REFERENCES

1. Orhan K, Delilbasi C, Cebesi I, Paksoy C. Prevalence and variations of pneumatized articular eminence: a study from Turkey. *Oral Surg Oral Med Oral Pathol Oral Radiol Endod.* 2005; 99(3): 349-54. DOI: <https://doi.org/10.1016/j.tripleo.2004.08.005>
2. Yavuz MS, Aras MH, G ng r H, B y kkurt. Prevalence of the pneumatized articular eminence in the temporal bone. *J Craniomaxillofac Surg.* 2009; 37(3): 137-9. DOI: <https://doi.org/10.1016/j.jcms.2009.01.006>
3. Miloglu O, Yilmaz AB, Yildirim E, Akgul HM. Pneumatization of the articular eminence on cone-beam computed tomography: prevalence, characteristics and a review of the literature. *Dentomaxillofac Radiol.* 2011; 40(2): 110-4. DOI: <https://doi.org/10.1259/dmfr/75842018>
4. Zamaninaser A, Rashidipoor R, Mosavat F, Ahmadi A. Prevalence of zygomatic air cell defect: panoramic radiographic study of a selected Esfehianian population. *Dent Res J (Isfahan).* 2012; 9(Suppl 1): S63-8.
5. Ladeira DB, Barbosa GL, Nascimento MC, Cruz AD, Freitas DQ, Almeida SM. Prevalence and characteristics of pneumatization of the temporal bone evaluated by cone beam computed tomography. *Int J Oral Maxillofac Surg.* 2013; 42(6): 771-5. DOI: <https://doi.org/10.1016/j.ijom.2012.12.001>

6. Shamshad MP, Kamath G, Babshet M, Srikanth HS, Doddamani L. Prevalence of temporal bone pneumatization in relation to temporomandibular joint: a computed tomographic study. *J Stomatol Oral Maxillofac Surg*. 2018; 119(2): 118-21. DOI: <https://doi.org/10.1016/j.jormas.2017.11.016>
7. Virapongse C, Sarwar M, Bhimani S, Sasaki C, Shapiro R. Computed tomography of temporal bone pneumatization: 1. Normal pattern and morphology. *AJR Am J Roentgenol*. 1985; 145(3): 473-81. DOI: <https://doi.org/10.2214/ajr.145.3.473>
8. Jadhav AB, Fellows D, Hand AR, Tadinada A, Lurie AG. Classification and volumetric analysis of temporal bone pneumatization using cone beam computed tomography. *Oral Surg Oral Med Oral Pathol Oral Radiol*. 2014; 117(3): 376-84. DOI: <https://doi.org/10.1016/j.oooo.2013.12.398>
9. Song SW, Jun BC, Kim H, Cho Y. Evaluation of temporal bone pneumatization with growth using 3D reconstructed image of computed tomography. *Auris Nasus Larynx*. 2017; 44(5): 522-7. DOI: <https://doi.org/10.1016/j.anl.2016.11.006>
10. Khojastepour L, Paknahad M, Abdalipur V, Paknahad M. Prevalence and characteristics of articular eminence pneumatization: a cone-beam computed tomographic study. *J Maxillofac Oral Surg*. 2018; 17(3): 339-44. DOI: <https://doi.org/10.1007/s12663-017-1033-8>
11. Tyndall DA, Matteson SR. Radiographic appearance and population distribution of the pneumatized articular eminence of the temporal bone. *J Oral Maxillofac Surg*. 1985; 43(7): 493-7.
12. Stoopler ET, Pinto A, Stanton DC, Mupparapu M, Sollecito TP. Extensive pneumatization of the temporal bone and articular eminence: an incidental finding in a patient with facial pain. Case report and review of literature. *Quintessence Int*. 2003; 34(3): 211-4.
13. Kaugars GE, Mercuri LG, Laskin DM. Pneumatization of the articular eminence of the temporal bone: prevalence, development, and surgical treatment. *J Am Dent Assoc*. 1986; 113(1): 55-7. DOI: <https://doi.org/10.14219/jada.archive.1986.0130>
14. Carter LC, Haller AD, Calamel AD, Pfaffenbach AC. Zygomatic air cell defect (ZACD). Prevalence and characteristics in a dental clinic outpatient population. *Dentomaxillofac Radiol*. 1999; 28(2): 116-22. DOI: <https://doi.org/10.1038/sj/dmfr/4600424>
15. Hofmann T, Friedrich RE, Wedl JS, Schmelzle R. Pneumatization of the zygomatic arch on pantomography. *Mund Kiefer Gesichtschir*. 2001; 5(3): 173-9. DOI: <https://doi.org/10.1007/s100060100289>
16. Orhan K, Delilbasi C, Orhan AI. Radiographic evaluation of pneumatized articular eminence in a group of Turkish children. *Dentomaxillofac Radiol*. 2006; 35(5): 365-70. DOI: <https://doi.org/10.1259/dmfr/77401728>
17. Srikanth HS, Patil K, Mahima VG. Zygomatic air cell defect: a panoramic radiographic study of a south Indian population. *Ind J Radiol Imaging*. 2010; 20(2): 112-4. DOI: <https://doi.org/10.4103/0971-3026.63052>
18. Park YH, Lee SK, Park BH, Son HS, Choi M, Choi KS et al. Radiographic evaluation of the zygomatic air cell defect. *Korean J Oral Maxillofac Radio*. 2002; 32(4): 207-12.
19. Gadda R, Patil NA, Salvi R. Zygomatic air cell defect: prevalence and characteristics in dental outpatient population. *J Contemp Dent*. 2012; 2(3): 69-72.
20. Patil K, Mahima VG, Malleshi SN, Srikanth HS. Prevalence of zygomatic air cell defect in adults—a retrospective panoramic radiographic analysis. *Eur J Radiol*. 2012; 81(5): 957-9. DOI: <https://doi.org/10.1016/j.ejrad.2011.01.081>
21. Gupta D, Sheikh S, Pallagatti S, Aggarwal A, Goyal G, Chidanandappa RN, et al. Zygomatic air cell defect: a panoramic radiographic study of a North Indian population. *J Investig Clin Dent*. 2013; (4)4: 247-51. DOI: <https://doi.org/10.1111/j.2041-1626.2012.00145.x>

22. Srivathsa SH, Malleshi SN, Patil K, Guledgud MV. A retrospective study of panoramic radiographs for zygomatic air cell defect in children. *Saudi J Oral Sci.* 2014; 1(2): 79-82. DOI: <https://doi.org/10.4103/1658-6816.138469>
23. Kishore M, Panat SR, Kishore A, Aggarwal A, Upadhyay N, Agarwal N. Prevalence of zygomatic air cell defect using orthopantomogram. *J Clin Diagn Res.* 2015; 9(9): ZC09-11. DOI: <https://doi.org/10.7860/JCDR/2015/9045.6437>
24. Nagaraj T, Nigam H, Balraj L, Santosh HN, Ghouse N, Tagore S. A population-based retrospective study of zygomatic air cell defect in Bengaluru. *J Med Radiol Pathol Surg.* 2016; 3: 5-8.
25. Bronoosh P, Shakibafard A, Mokhtare MR, Munesi Rad T. Temporal bone pneumatization: a computed tomography study of pneumatized articular tubercle. *Clin Radiol.* 2014; 69(2): 151-6. DOI: <https://doi.org/10.1016/j.crad.2013.09.006>
26. İlğ y M, D Iekoğlu S, Fişekçioğlu E, Ersan N, İlğ y D. Evaluation of pneumatization in the articular eminence and roof of the glenoid fossa with cone-beam computed tomography. *Balkan Med J.* 2015; 32(1): 64-8. DOI: <https://doi.org/10.5152/balkanmedj.2015.15193>
27. Honda K, Kawashima S, Kashima M, Sawada K, Shinoda K, Sugisaki M. Relationship between sex, age, and the minimum thickness of the roof of the glenoid fossa in normal temporomandibular joints. *Clin Anat.* 2005; 18(1): 23-6.
28. Al-Ekrish AA, Alorainy IA. Apparent discontinuity of the roof of the glenoid fossa on cone-beam computed tomography images of an asymptomatic temporomandibular joint. *Oral Radiol.* 2016; 32(1): 61-5. DOI: <http://dx.doi.org/10.1007/s11282-015-0207-7>
29. Ahlqvist JB, Isberg AM. Bone demarcation of the temporomandibular joint. Validity of clinical assessment of bone thickness by means of CT. *Acta Radiol.* 1998; 39(6): 649-55.
30. Ahlqvist JB, Isberg AM. Validity of computed tomography in imaging thin walls of the temporal bone. *Dentomaxillofac Radiol.* 1999; 28(1): 13-9. DOI: <https://doi.org/10.1038/sj.dmfr.4600398>
31. Eckerdal O, Ahlqvist J. Thin bony walls of the temporomandibular joint. Morphologic properties and tomographic reproduction. *Acta Radiol Diagn.* 1979; 20(2): 385-92.
32. Betz BW, Wiener MD. Air in the temporomandibular joint fossa: CT sign of temporal bone fracture. *Radiology.* 1991; 180(2): 463-6. DOI: <https://doi.org/10.1148/radiology.180.2.2068313>
33. Montaser A, Goyal M, Weiner MA. Air in temporomandibular joint: an indirect, specific CT sign of temporal bone fracture in the setting of head trauma. *J Trauma.* 2011; 70(4): E73. DOI: <https://doi.org/10.1097/TA.0b013e3181e9c14d>
34. Ejima K, Schulze D, Stippig A, Matsumoto K, Rottke D, Honda K. Relationship between the thickness of the roof of glenoid fossa, condyle morphology and remaining teeth in asymptomatic European patients based on cone beam CT data sets. *Dentomaxillofac Radiol.* 2013; 42(3): 90929410. DOI: <https://doi.org/10.1259/dmfr/90929410>
35. Friedrich RE, Viezens L, Grzyska U. Pneumatization of the zygomatic process of temporal bone on computed tomograms. *GMS Interdiscip Plast Reconstr Surg DGPW.* 2016; 5: Doc16. DOI: <https://doi.org/10.3205/iprs000095>
36. Balzeau A, Grimaud-Herv D. Cranial base morphology and temporal bone pneumatization in Asian *Homo erectus*. *J Hum Evol* 2006; 51(4): 350-9. DOI: <https://doi.org/10.1016/j.jhevol.2006.04.007>