



*Figure 1. Orthopantomogram at 8 years old*



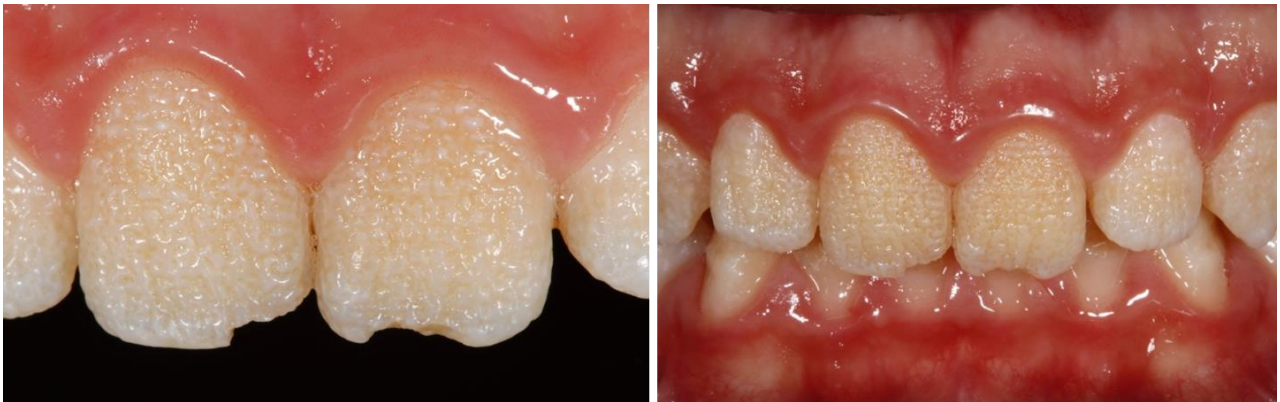

*Figure 2. Frontal view of Hypoplastic Amelogenesis imperfecta*



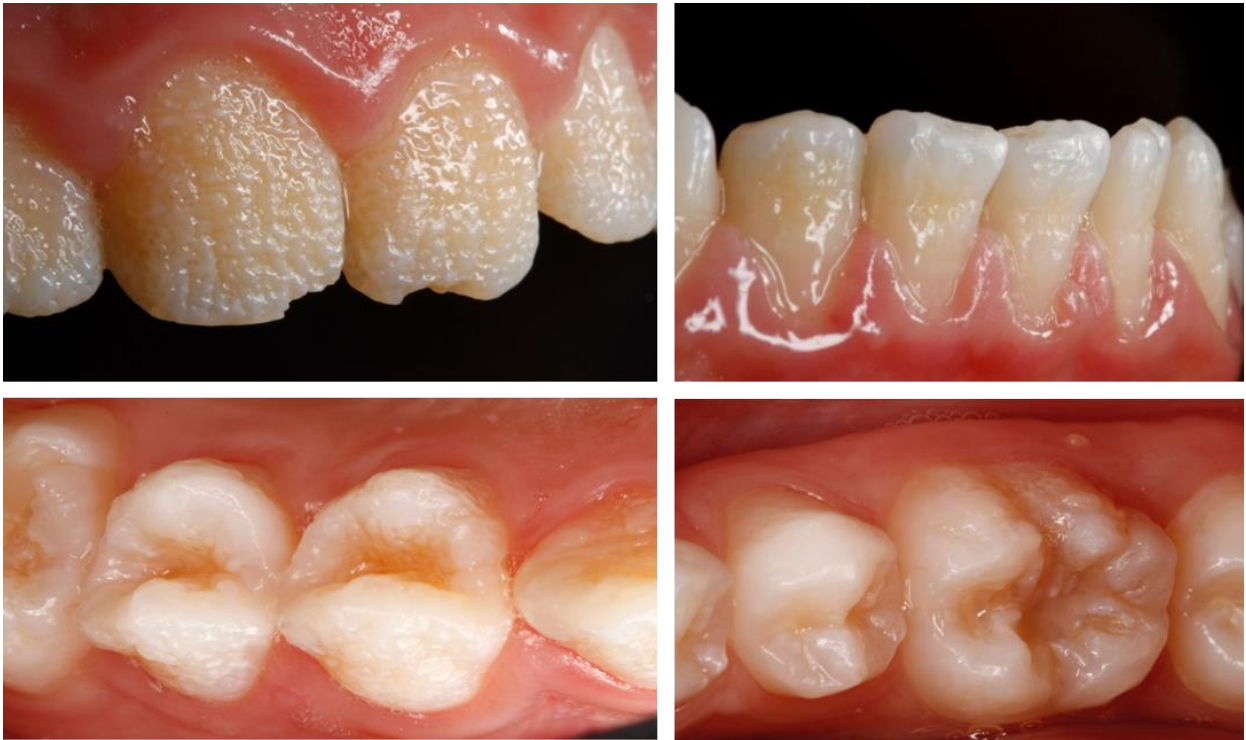

*Figure 3. View of upper incisors, lower incisors, premolar and molar with Amelogenesis imperfecta*



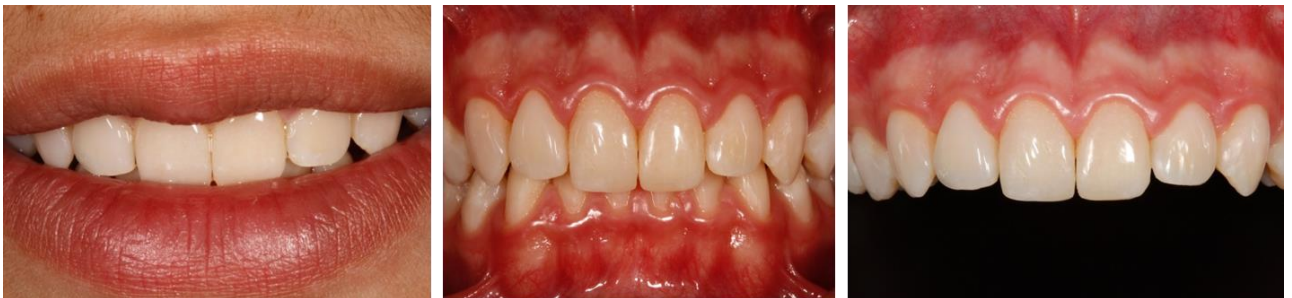

*Figure 4. Frontal view of completed treatment with direct resin veneers*