

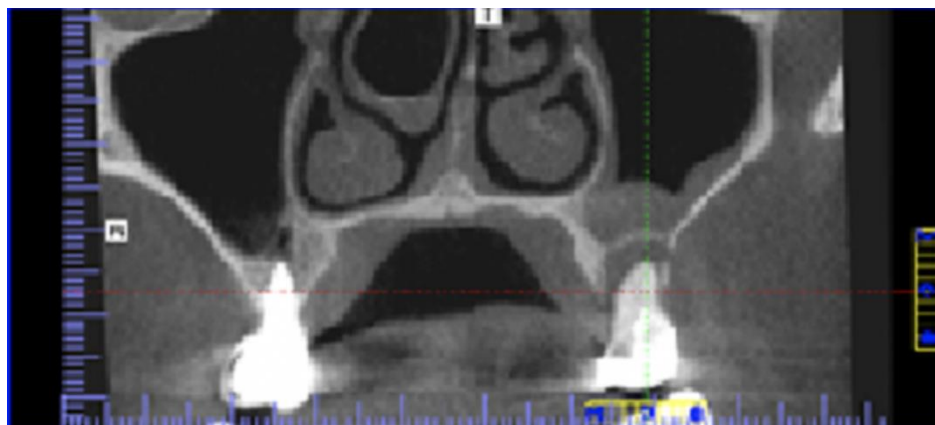


Figure 1. Female patient, 50 years of age, presents a fenestration in the mesiobuccal root of tooth 26

Source: by authors

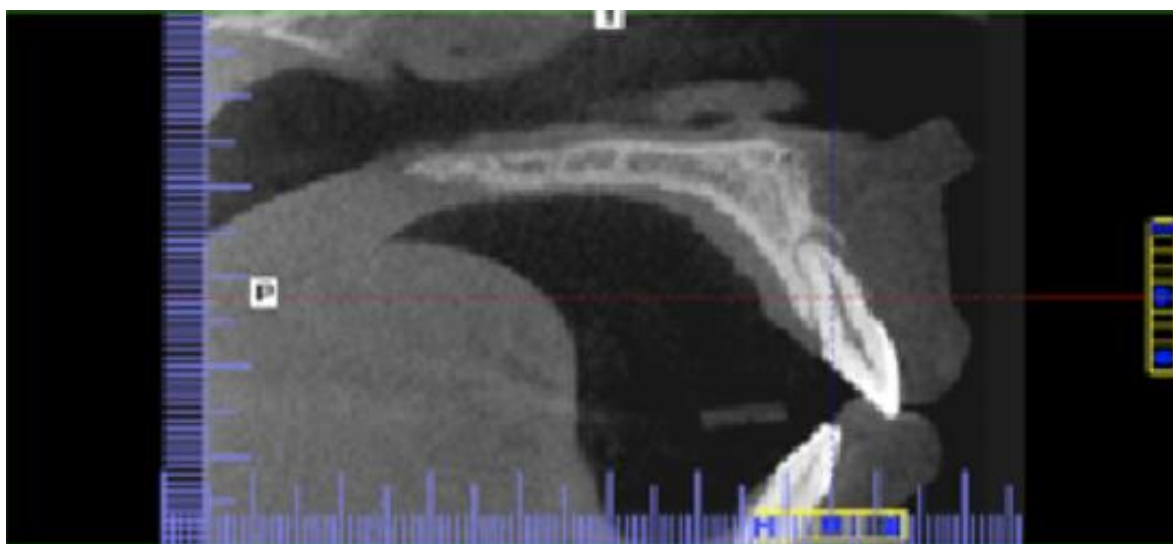

Figure 2. Female patient, 35 years of age, presents a dehiscence in tooth 21

Source: by authors